

## PennHIP Report

Referring Veterinarian: Dr Michael Mawhorter

Email: mike@linestreetvet.com

Clinic Name: Line Street Veterinary Hospital

Clinic Address: 520 N Line St  
Columbia City, IN 46725

Phone: (260) 244-5626

Fax: (260) 244-5845

## Patient Information

Client: Thorpe, ROBIN

Patient Name: 6809-RED

Reg. Name: Red Thorpe

PennHIP Num: 128738

Species: Canine

Date of Birth: 26 Nov 2018

Sex: Female

Date of Study: 02 Apr 2019

Date of Report: 08 Apr 2019

Tattoo Num:

Patient ID: 40738

Registration Num: 5509082003

Microchip Num: 981020025316809

Breed: GOLDEN RETRIEVER

Age: 18 weeks

Weight: 33 lbs/15 kgs

Date Submitted: 02 Apr 2019

## Findings

Distraction Index (DI): Right DI = 0.50, Left DI = 0.47.

Osteoarthritis (OA): No radiographic evidence of OA for either hip.

Cavitation/Other Findings: No cavitation present.

## Interpretation

Distraction Index (DI): The laxity ranking is based on the hip with the greater laxity (larger DI). In this case the DI used is 0.50.

OA Risk Category: The DI is between 0.50 and 0.69. This patient is at moderate risk for hip OA.

Distraction Index Chart:



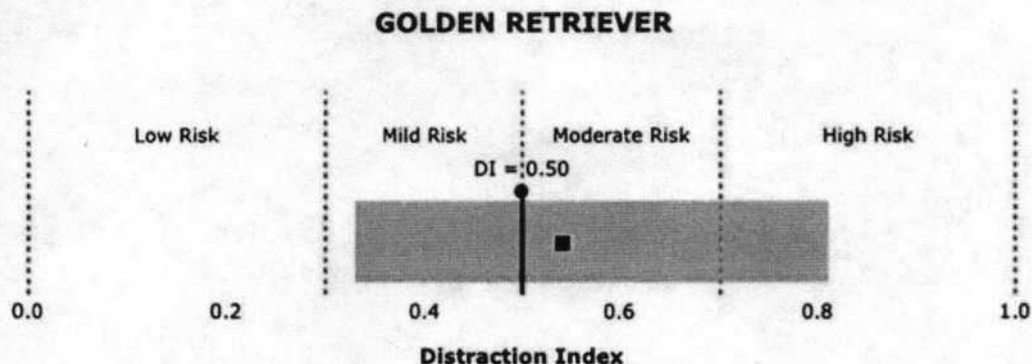

**BREED STATISTICS:** This interpretation is based on a cross-section of 19622 canine patients of the GOLDEN RETRIEVER breed in the AIS PennHIP database. The gray strip represents the central 90% range of DIs (0.33 - 0.81) for the breed. The breed average DI is 0.54 (solid square). The patient DI is the solid circle (0.50).

**SUMMARY:** The degree of laxity (DI = 0.50) falls within the central 90% range of DIs for the breed. This amount of hip laxity places the hip at a moderate risk to develop hip OA. No radiographic evidence of OA for either hip.